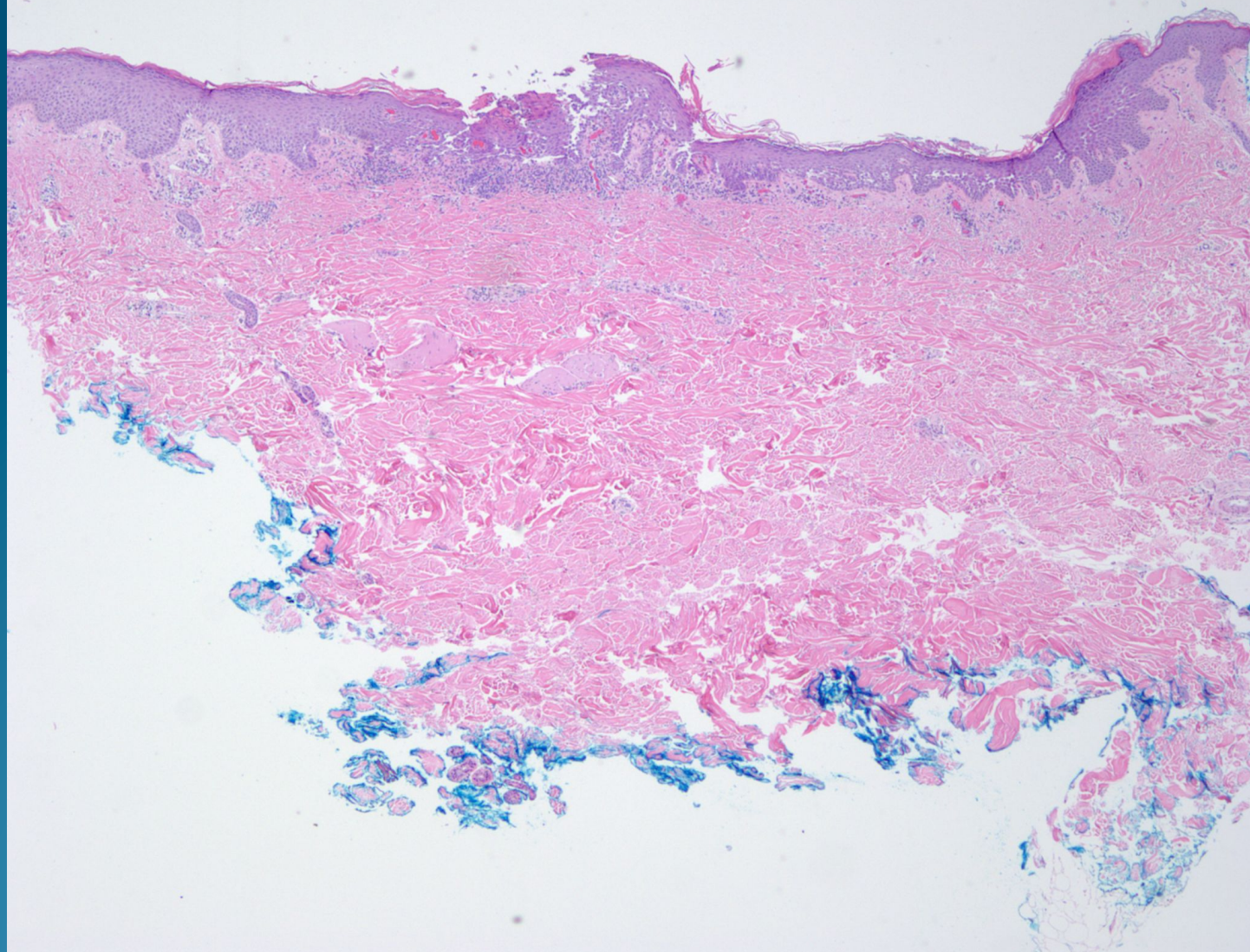
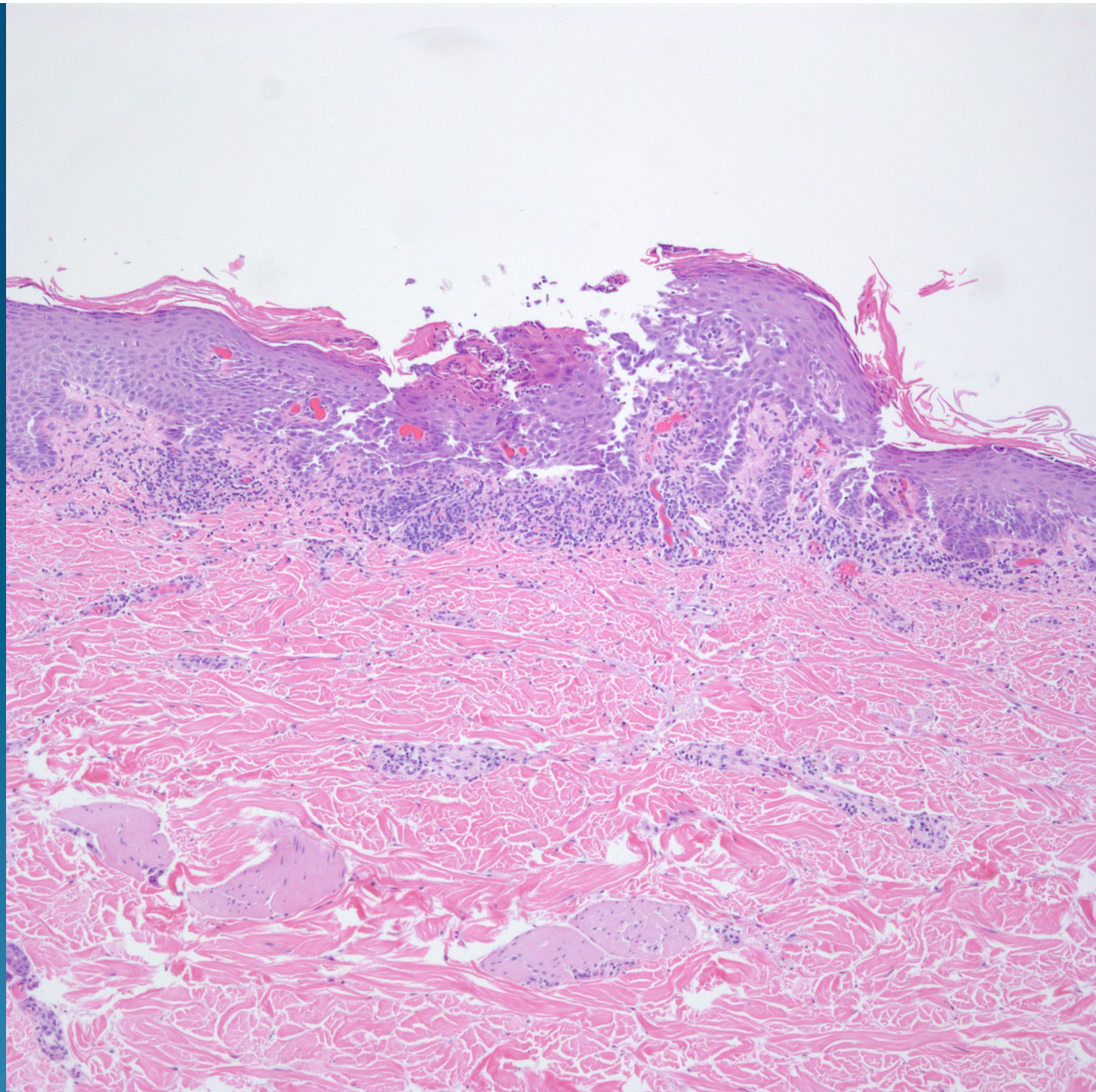
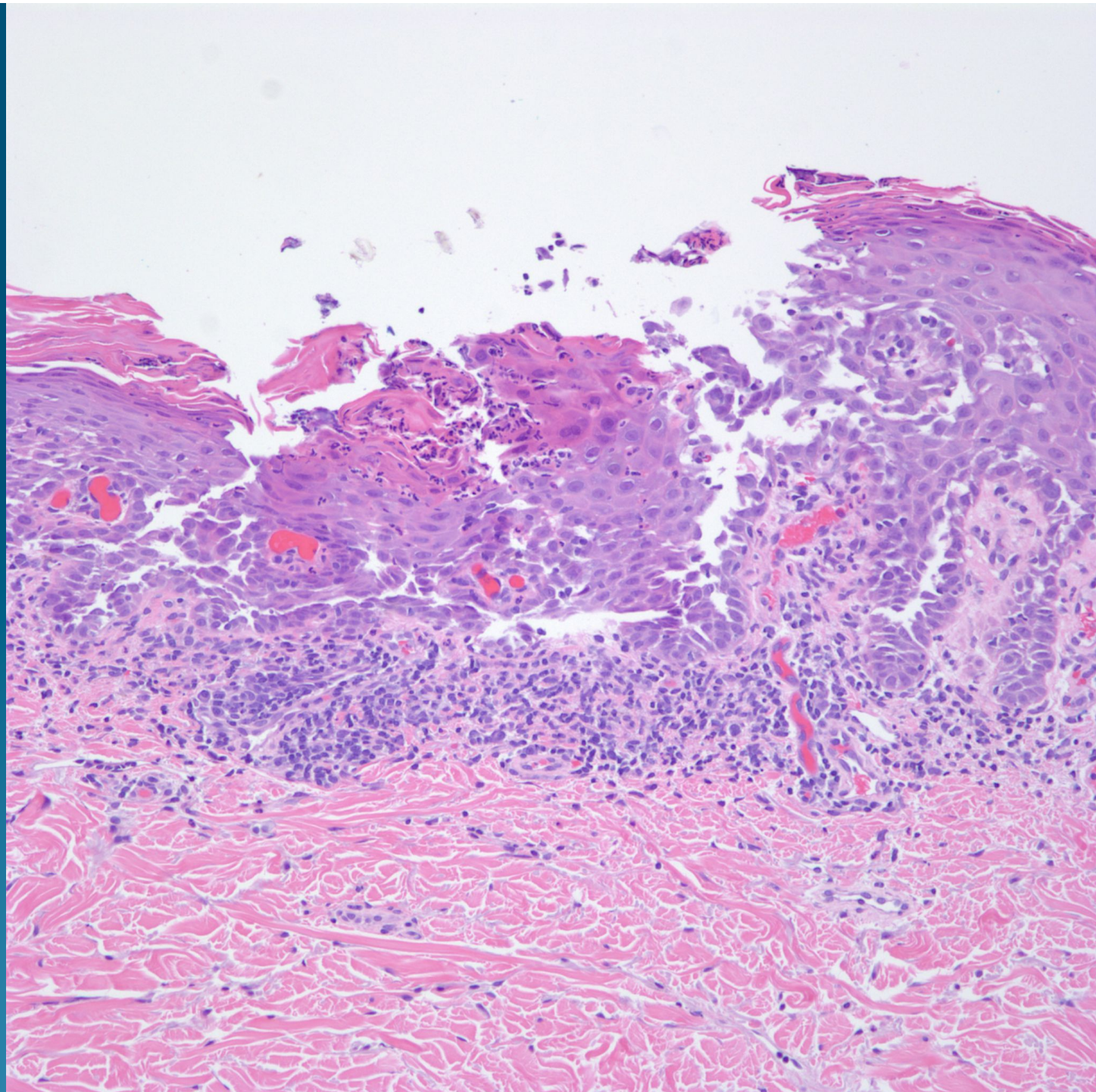
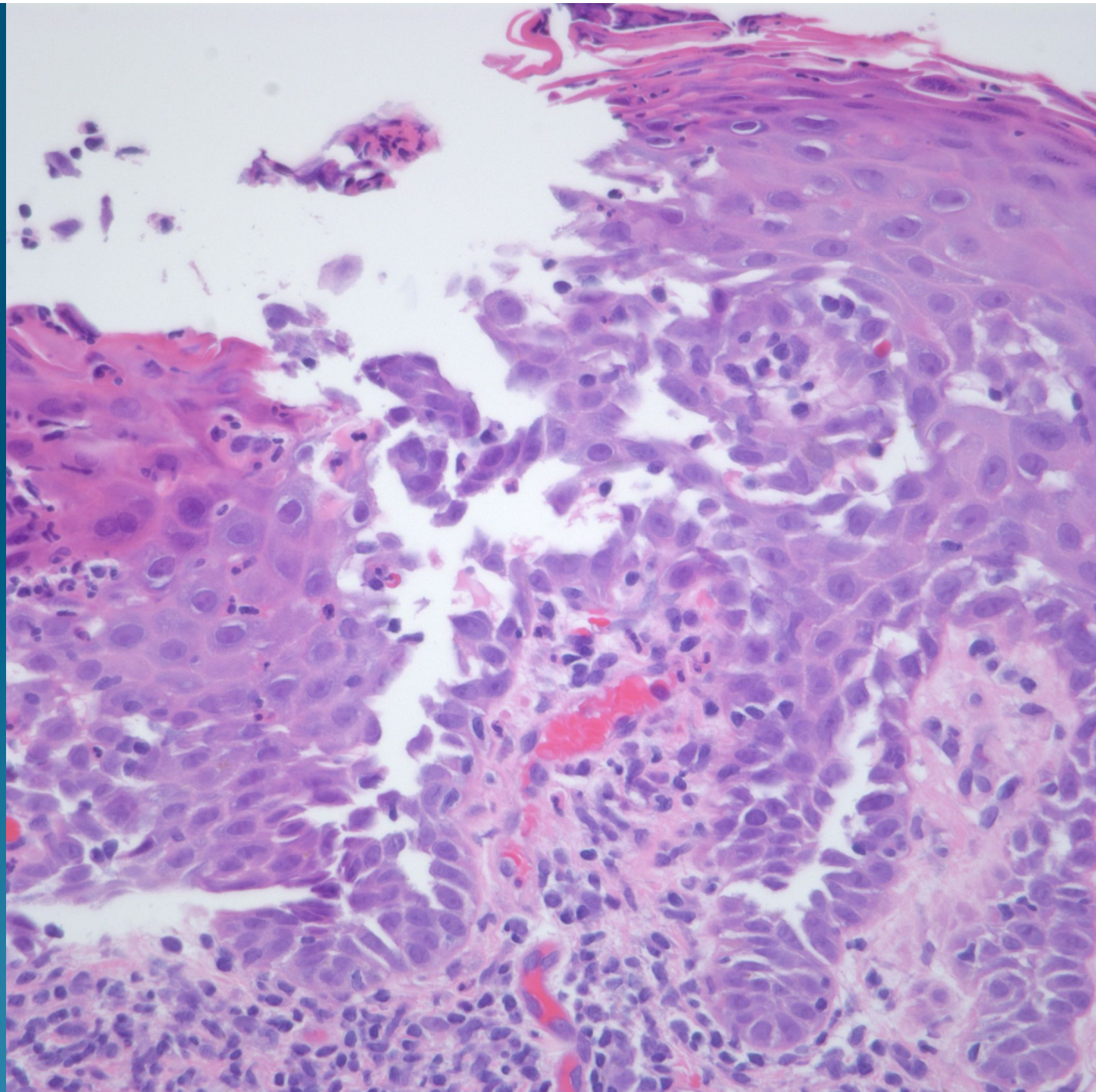
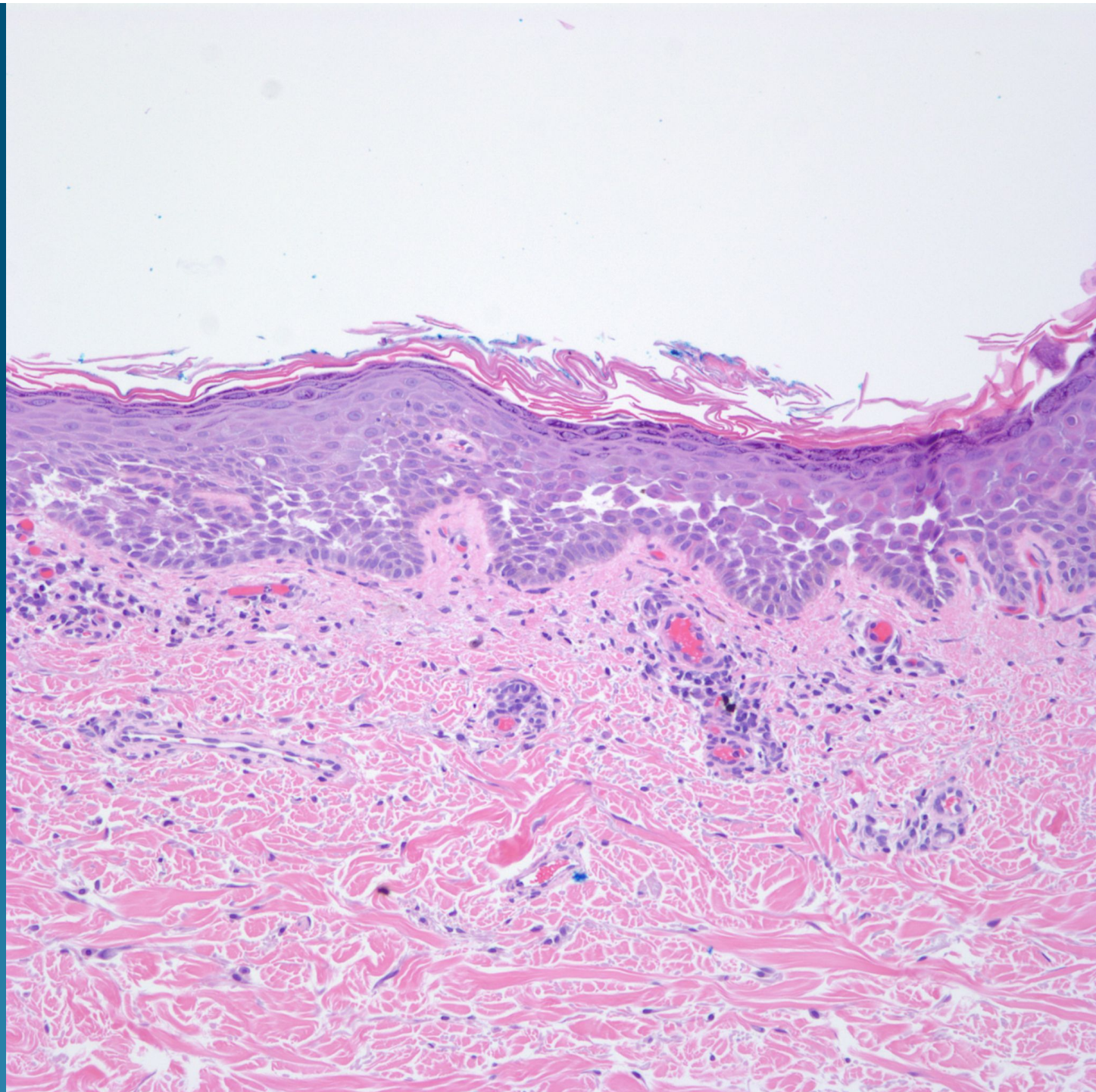


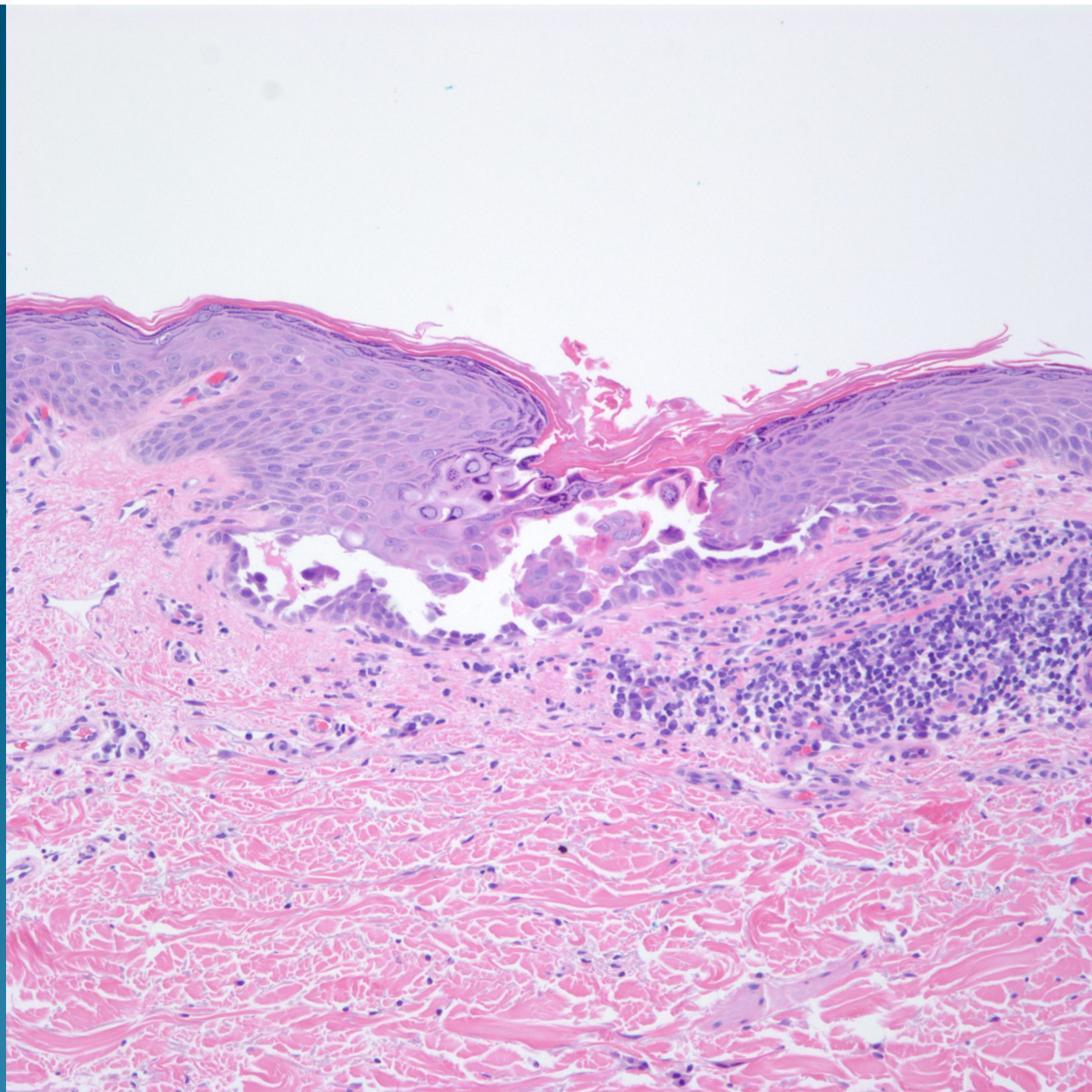


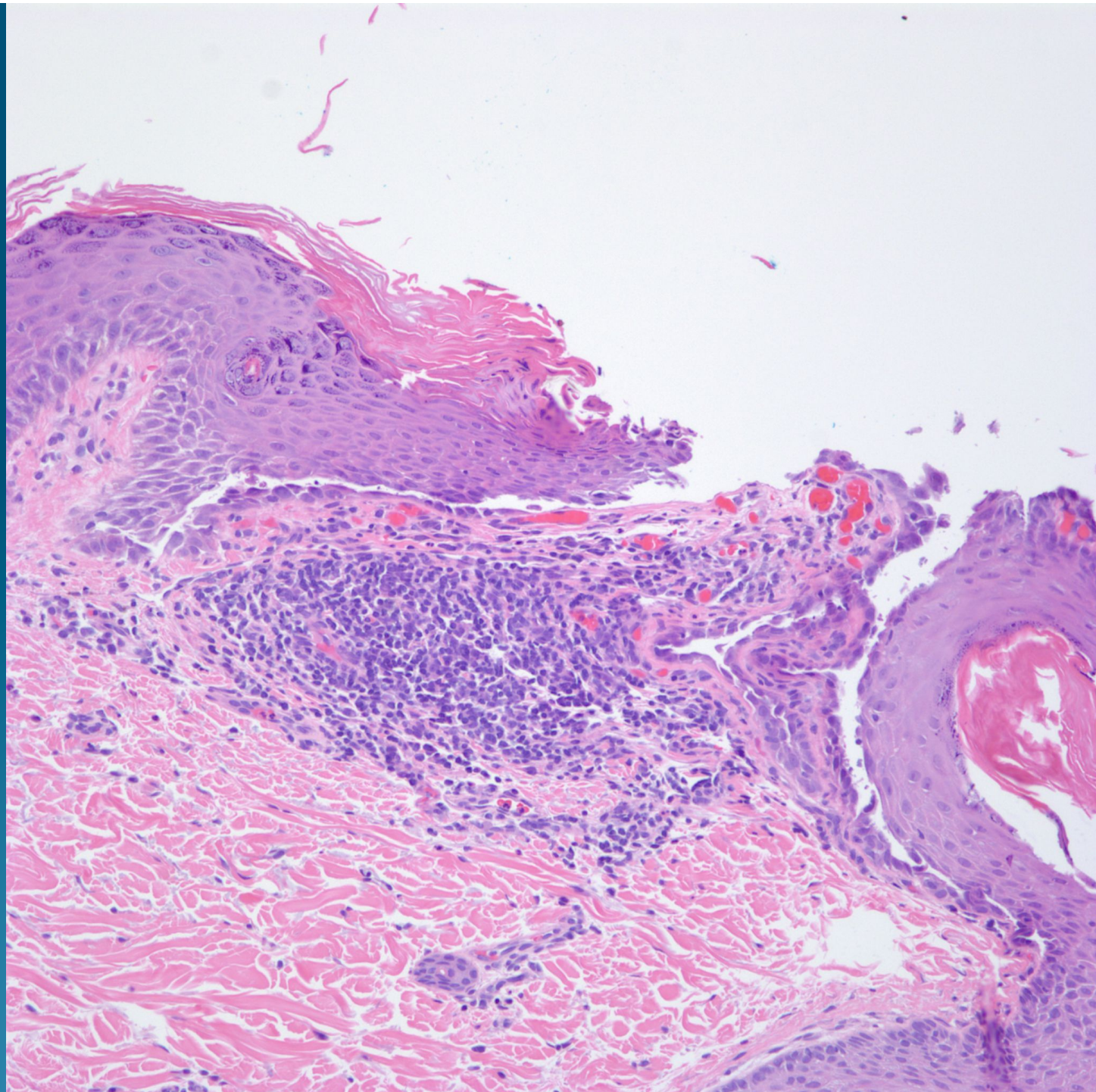












How many patterns of acantholysis are present in this case of Grover's disease

Answer-4

